

Fingolimod in pediatric multiple sclerosis

three case reports

Ferilli, Michela Ada Noris; Papetti, Laura; Valeriani, Massimiliano

Published in:
Neurological Sciences

DOI (link to publication from Publisher):
[10.1007/s10072-021-05076-7](https://doi.org/10.1007/s10072-021-05076-7)

Creative Commons License
CC BY 4.0

Publication date:
2021

Document Version
Accepted author manuscript, peer reviewed version

[Link to publication from Aalborg University](#)

Citation for published version (APA):
Ferilli, M. A. N., Papetti, L., & Valeriani, M. (2021). Fingolimod in pediatric multiple sclerosis: three case reports. *Neurological Sciences*, 42(Suppl 1), 19-23. <https://doi.org/10.1007/s10072-021-05076-7>

General rights

Copyright and moral rights for the publications made accessible in the public portal are retained by the authors and/or other copyright owners and it is a condition of accessing publications that users recognise and abide by the legal requirements associated with these rights.

- Users may download and print one copy of any publication from the public portal for the purpose of private study or research.
- You may not further distribute the material or use it for any profit-making activity or commercial gain
- You may freely distribute the URL identifying the publication in the public portal -

Take down policy

If you believe that this document breaches copyright please contact us at vbn@aub.aau.dk providing details, and we will remove access to the work immediately and investigate your claim.



Fingolimod in pediatric multiple sclerosis: three case reports

Michela Ada Noris Ferilli¹ · Laura Papetti¹ · Massimiliano Valeriani^{1,2} 

Received: 11 November 2020 / Accepted: 18 January 2021
© Fondazione Società Italiana di Neurologia 2021

Abstract

Treatment for pediatric-onset multiple sclerosis (POMS) currently reflects treatment for adult-onset MS, despite some differences in its clinical course. First-choice treatment of POMS generally consists of interferon β -1a or glatiramer acetate, with therapies such as natalizumab or fingolimod reserved for second-choice treatment. In cases of severe disease, both fingolimod and natalizumab can be considered first-choice therapy. This paper presents three case histories of patients with POMS and highlights the different uses of fingolimod within the POMS treatment algorithm. The first and third cases are examples of escalation therapy, both in females aged 16 to 17 years, with fingolimod administering as second choice following disease progression. The second case is an example of using fingolimod as first-choice therapy, given to a 12-year-old male with severe disease. In all three cases, over a period of approximately 1 year after the initiation of fingolimod treatment, there was no further disease progression and no adverse events were recorded.

Keywords Fingolimod · First-choice therapy · Multiple sclerosis · Pediatric patients

Introduction

Multiple sclerosis (MS) generally manifests between the age of 20 and 40 years. However, between 3 and 10% of MS is pediatric-onset MS (POMS), i.e., MS with an onset before the age of 18 years [1–3]. POMS is associated with higher rates of inflammation and relapse than adult-onset MS (AOMS), and sufferers are likely to reach stages of irreversible disability at a younger age than those diagnosed in adulthood [2, 4, 5].

Despite the differences between POMS and AOMS in terms of clinical symptoms and disease course, treatment strategies for POMS currently follow the recommendations for AOMS, meaning that treatment is not necessarily suited to the developmental stages of younger individuals [4]. Until recently, treatment of POMS has been further confounded by the lack of clinical trials, owing to the rarity of the disease. Early diagnosis and appropriate treatment of POMS are clearly critical to help improve outcomes.

Current first-choice therapies for POMS include immunomodulatory agents such as interferon β -1a (Avonex®, Biogen, Cambridge, MA, USA; and Rebif®, EMD Serono, Inc., Rockland, MA, USA) and glatiramer acetate (Copaxone®, Teva, Petah Tikva, Israel) [6]. However, relapses during first-choice therapy should prompt escalation to second-choice therapies such as fingolimod, natalizumab, or rituximab. Clinical trials are ongoing to evaluate the efficacy of ocrelizumab, alemtuzumab, and dimethyl fumarate; however, these treatments have not been approved for POMS yet. Furthermore, patients with rapidly evolving severe relapsing-remitting MS should be prescribed second-choice therapies from the onset [7]. This report presents three case studies in POMS, which help to highlight the best therapeutic approach, the benefits of an early switch to effective second-choice treatment, and the use of fingolimod as first-choice treatment in severe cases of POMS.

Clinical cases

Case 1

A 16-year-old female with a confirmed diagnosis of severe MS in January 2018, according to the McDonald 2010 [8] and International Pediatric Multiple Sclerosis Study Group (IPMSSG) 2013 [9] criteria, was admitted to the Department

✉ Massimiliano Valeriani
m.valeriani@tiscali.it

¹ Neurology Ward Unit, Bambino Gesù Children's Hospital, Piazza di Sant'Onofrio, 4, 00165 Rome, Italy

² Center for Sensory-Motor Interaction, Aalborg University, Aalborg, Denmark

of Neurology, Bambino Gesù Children's Hospital, Rome, Italy, in September 2017. The patient presented with migraine and upper limb paresthesia. A magnetic resonance imaging (MRI) scan upon admission showed multiple cerebral and spinal cord lesions.

First-choice treatment with glatiramer acetate was initiated in this patient in January 2018 but a suboptimal response to therapy was noted after 1 year of treatment as MRI scans of the brain, brain stem, and cervical spinal cord showed new lesions without any symptoms. In February 2019, following disease progression, her treatment was switched to second-choice therapy with fingolimod 0.50 mg/day orally. The patient was vaccinated against hepatitis B virus, rubella, and mumps before fingolimod initiation. No adverse events were recorded during the treatment, and an MRI scan performed in June 2019, in September 2019, and in February 2020, after 1 year of treatment, showed no further disease progression. During the progression of the disease, the Expanded Disability Status Scale (EDSS) was 3. At the last follow-up visit, the patient showed no disabilities and had a normal neurological examination (EDSS = 0) and subsequently continued fingolimod treatment.

Case 2

A 12-year-old male was admitted to the Department of Neurology, Bambino Gesù Children's Hospital, Rome, Italy, in January 2019 with optic neuritis in the left eye. An MRI scan upon admission provided evidence of numerous infratentorial and spinal lesions (Fig. 1), while autoimmunity screening was normal, and he was diagnosed with aggressive MS. In March 2019, treatment with first-choice fingolimod (0.25 mg/day orally) was initiated in this patient, with no adverse events recorded during the course of treatment. Subsequent MRI scans in September 2019 and April 2020, after 11 months of fingolimod treatment showed no signs of disease progression. At the onset, EDSS was 2. At the last follow-up visit, the patient had a normal neurological examination (EDSS = 0) and continues on fingolimod treatment.

Case 3

In April 2016, a 17-year-old female was admitted to the Department of Neurology, Bambino Gesù Children's Hospital, Rome, Italy, with hyposthenia on the right side of her body (EDSS = 3) and was diagnosed with MS based on the McDonald 2010 [8] and IPMSSG 2013 [9] criteria. The patient had a previous history of Epstein-Barr virus infection. An MRI scan upon admission showed multiple supra and subtentorial cerebral lesions.

First-choice treatment with interferon β 1a was initiated in August 2016, and the patient remained stable until May 2018 when a follow-up MRI showed a new brain lesion.

Subsequently, in August 2018, the patient was switched to second-choice treatment with fingolimod (0.50 mg/day orally). The patient was vaccinated against varicella 2 months before starting treatment and the second dose 1 month before therapy with fingolimod. No adverse events were recorded during treatment, and a follow-up MRI scan performed in January 2019, in September 2019, and in January 2020 after 1 year and 5 months of treatment showed no signs of disease progression. Neurological examination at the last follow-up visit was unremarkable (EDSS = 0), and the patient is currently on continued fingolimod treatment.

Discussion

The clinical cases presented here highlight different uses of fingolimod within the POMS treatment algorithm, with the first and third cases being examples of escalation therapy, while the second case being an example of use of Fingolimod as first-choice therapy. In all three cases, no adverse events were recorded during treatment, and no disease progression was seen at the last follow-up after initiation of fingolimod treatment, indicating that fingolimod was effective and well-tolerated in these patients over the time periods monitored.

Fingolimod is the first oral disease-modifying treatment available for MS and was approved in the USA and Canada for relapsing-remitting AOMS in 2010 and POMS (age 10 to 17 years) in 2018 [10]. A Cochrane review of six studies in AOMS found an advantage with fingolimod over interferon β -1a in terms of freedom from relapse, but no difference in freedom from disability [11]. Fingolimod was associated with more adverse events than interferon β -1a during the first 6 months of treatment, but the tolerability profiles were similar by 12 months [11]. Interestingly, this review also showed evidence of better quality of life during the first 6 months of treatment in patients taking fingolimod than in those taking interferon β -1a [11].

Data on fingolimod in POMS are still limited, but evidence for a potential benefit in this population is accumulating. The PARADIGMS study, which followed 215 patients with POMS for 2 years, found a significantly reduced annualized relapse rate with fingolimod compared with interferon β -1a (0.12 vs. 0.67; absolute difference, 0.55 relapses; relative difference, 82%; $P < 0.001$) but with a higher rate of serious adverse events (16.8% vs. 6.5%) [12]. A retrospective study of 17 patients with MS under the age of 18 years reported only one patient with a relapse and a new lesion on MRI after starting treatment with fingolimod and reported no adverse events [13]. In that case series, eight of 17 patients maintained their Expanded Disability Status Scale (EDSS) scores after treatment with fingolimod, and nine had improvements in their EDSS scores with treatment. However, the follow-up

Fig. 1 **a** Axial T2 FLAIR MRI showing multiple periventricular lesions, **b** axial T1 contrast-enhanced MRI showing abnormal enhancement throughout the left optic nerve, and **c** sagittal T2 MRI showing a lesion in the right middle cerebellar peduncle. Abbreviations: MRI, magnetic resonance imaging; FLAIR, fluid attenuated inversion recovery

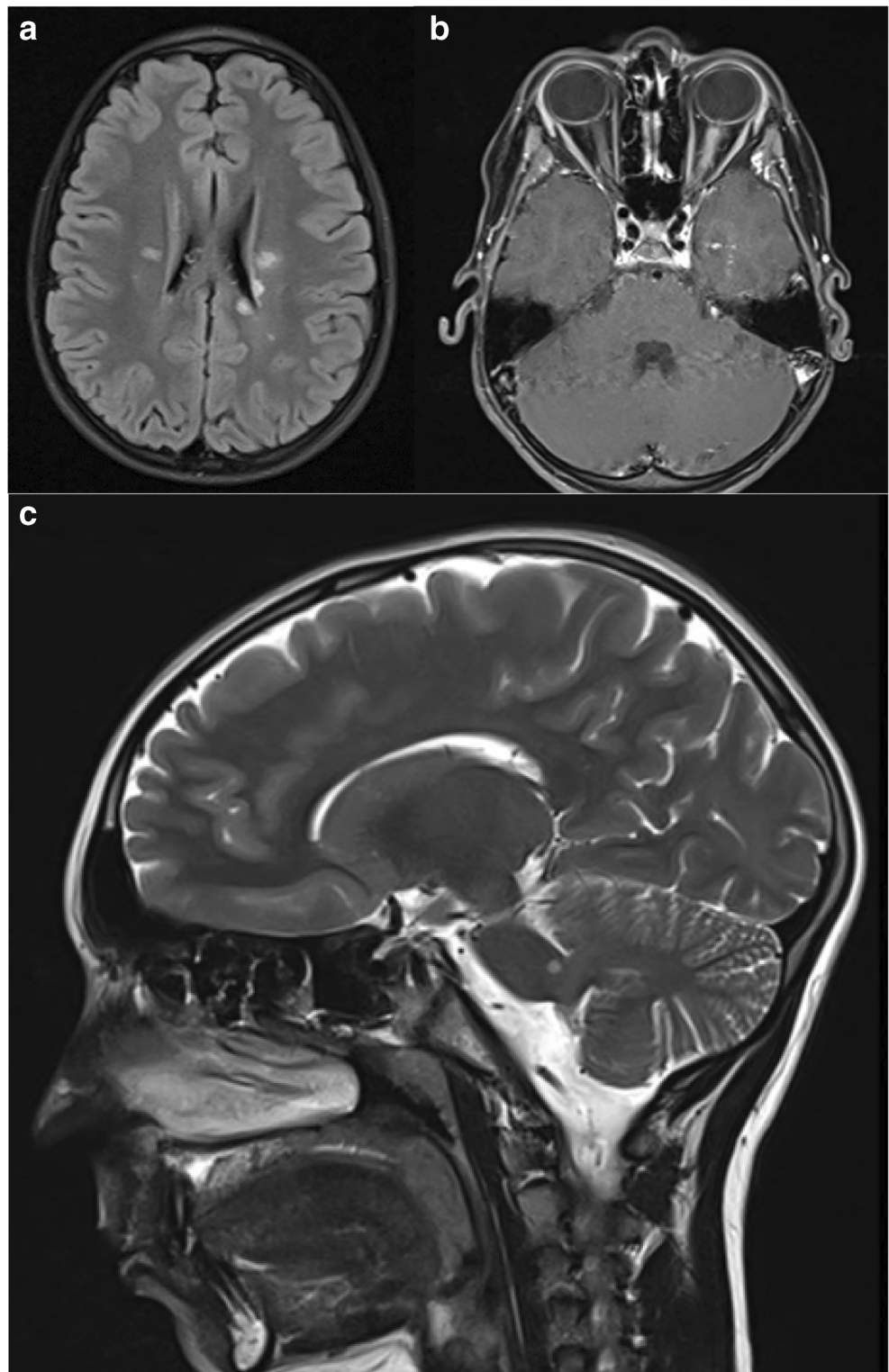

time was <18 months in these patients, and the mean follow-up time was 8.6 months [13], which is similar to the 9-month follow-up time in the three patients reported here.

The three cases presented here reflect topics widely discussed in the management of POMS: (1) when to initiate

therapy and choice of escalation therapy versus induction therapy at onset and (2) early identification of suboptimal responders. As for the choice of therapy, apart from fingolimod, natalizumab is approved as second-choice therapy in POMS. Several observational studies have shown that natalizumab

consistently reduces disease activity in POMS [14–17]. Ocrelizumab, alemtuzumab, and dimethyl fumarate have not been approved for use in children, although randomized controlled clinical trials are underway to evaluate the efficacy and safety of ocrelizumab and dimethyl fumarate in POMS.

At present, no criteria for identifying suboptimal responders have been validated. In the absence of validated criteria, Cohen and colleagues suggested a combination of three parameters that include clinical course, subjective impressions of the patient and physician concerning impairments in function affecting daily activities, and significant MRI changes indicating persistent inflammatory disease [18].

Fingolimod is reported to be effective and well-tolerated upon oral administration, has a good safety profile, and was, therefore, the preferred choice for the treatment of the three patients described here. Importantly, our case studies demonstrate the feasibility of treatment with fingolimod for POMS as either first- or second-choice treatment. However, the results must also be viewed with caution given the short follow-up in each case to date. Further studies are required to fully determine the place of fingolimod and indeed all currently available second-choice treatments in the management of POMS.

Acknowledgements We would like to thank Marion Barnett who prepared the first draft of this article on behalf of Springer Healthcare Communications.

Code availability Not applicable.

Author contribution Michela Ada Noris Ferilli was involved in data collection and writing and reviewing the manuscript drafts. Laura Papetti was involved in data collection, and Massimiliano Valeriani was involved in writing and reviewing the manuscript drafts and final editing of the manuscript. All authors have read and approved the final draft of the manuscript before submission.

Funding No funding was received for this study. Support for medical writing and manuscript preparation was funded by Novartis Farma, Italy. This medical writing assistance was funded by Novartis.

Data availability Not applicable.

Declarations

Conflict of interest The authors declare that they have no conflicts of interest.

Ethics approval and consent to participate Ethical approval was obtained from the local ethics committee of the Bambino Gesù Children's Hospital, Rome.

Consent for publication Informed consent to publish was obtained from legal guardians.

References

1. Feng J, Rensel M (2019) Review of the safety, efficacy and tolerability of fingolimod in the treatment of pediatric patients with relapsing-remitting forms of multiple sclerosis (RRMS). *Pediatric Health Med Ther* 10:141–146. <https://doi.org/10.2147/PHMT.S220817>
2. Renoux C, Vukusic S, Mikaeloff Y, Edan G, Clanet M, Dubois B, Debouverie M, Brochet B, Lebrun-Frenay C, Pelletier J, Moreau T, Lubetzki C, Vermersch P, Rouillet E, Magy L, Tardieu M, Suissa S, Confavreux C, Adult Neurology Departments KSG (2007) Natural history of multiple sclerosis with childhood onset. *N Engl J Med* 356(25):2603–2613. <https://doi.org/10.1056/NEJMoa067597>
3. Yeshokumar AK, Narula S, Banwell B (2017) Pediatric multiple sclerosis. *Curr Opin Neurol* 30(3):216–221. <https://doi.org/10.1097/WCO.0000000000000452>
4. Schwarz A, Balint B, Korporal-Kuhnke M, Jarius S, von Engelhardt K, Furwentsches A, Bussmann C, Ebinger F, Wildemann B, Haas J (2017) B-cell populations discriminate between pediatric- and adult-onset multiple sclerosis. *Neurol Neuroimmunol Neuroinflamm* 4(1):e309. <https://doi.org/10.1212/NXI.0000000000000309>
5. Ghezzi A, Amato MP, Makhani N, Shreiner T, Gartner J, Tenenbaum S (2016) Pediatric multiple sclerosis: conventional first-line treatment and general management. *Neurology* 87(9 Suppl 2):S97–S102. <https://doi.org/10.1212/WNL.0000000000002823>
6. Simone M, Chitnis T (2016) Use of disease-modifying therapies in pediatric MS. *Curr Treat Options Neurol* 18(8):36. <https://doi.org/10.1007/s11940-016-0420-7>
7. Gajofatto A, Benedetti MD (2015) Treatment strategies for multiple sclerosis: when to start, when to change, when to stop? *World J Clin Cases* 3(7):545–555. <https://doi.org/10.12998/wjcc.v3.i7.545>
8. Polman CH, Reingold SC, Banwell B, Clanet M, Cohen JA, Filippi M, Fujihara K, Havrdova E, Hutchinson M, Kappos L, Lublin FD, Montalban X, O'Connor P, Sandberg-Wollheim M, Thompson AJ, Waubant E, Weinshenker B, Wolinsky JS (2011) Diagnostic criteria for multiple sclerosis: 2010 revisions to the McDonald criteria. *Ann Neurol* 69(2):292–302. <https://doi.org/10.1002/ana.22366>
9. Krupp LB, Tardieu M, Amato MP, Banwell B, Chitnis T, Dale RC, Ghezzi A, Hintzen R, Kornberg A, Pohl D, Rostasy K, Tenenbaum S, Wassmer E, International Pediatric Multiple Sclerosis Study G (2013) International Pediatric Multiple Sclerosis Study Group criteria for pediatric multiple sclerosis and immune-mediated central nervous system demyelinating disorders: revisions to the 2007 definitions. *Mult Scler* 19(10):1261–1267. <https://doi.org/10.1177/1352458513484547>
10. Rensel M (2019) Long-term treatment strategies of pediatric multiple sclerosis, including the use of disease modifying therapies. *Children (Basel)* 6(6):73. <https://doi.org/10.3390/children6060073>
11. La Mantia L, Tramacere I, Firwana B, Pacchetti I, Palumbo R, Filippini G (2016) Fingolimod for relapsing-remitting multiple sclerosis. *Cochrane Database Syst Rev* 4:CD009371. <https://doi.org/10.1002/14651858.CD009371.pub2>
12. Chitnis T, Arnold DL, Banwell B, Bruck W, Ghezzi A, Giovannoni G, Greenberg B, Krupp L, Rostasy K, Tardieu M, Waubant E, Wolinsky JS, Bar-Or A, Stites T, Chen Y, Putzki N, Merschhemke M, Gartner J, Group PS (2018) Trial of fingolimod versus interferon beta-1a in pediatric multiple sclerosis. *N Engl J Med* 379(11):1017–1027. <https://doi.org/10.1056/NEJMoa1800149>

13. Fragoso YD, Alves-Leon SV, Barreira AA, Callegaro D, Brito Ferreira ML, Finkelsztein A, Gomes S, Magno Goncalves MV, Moraes Machado MI, Marques VD, Cunha Matta AP, Papais-Alvarenga RM, Apostolos Pereira SL, Tauil CB (2015) Fingolimod prescribed for the treatment of multiple sclerosis in patients younger than age 18 years. *Pediatr Neurol* 53(2):166–168. <https://doi.org/10.1016/j.pediatrneurol.2015.03.024>
14. Amal-Garcia C, Garcia-Montero MR, Malaga I, Millan-Pascual J, Oliva-Nacarino P, Ramio-Torrenta L, Oreja-Guevara C (2013) Natalizumab use in pediatric patients with relapsing-remitting multiple sclerosis. *Eur J Paediatr Neurol* 17(1):50–54. <https://doi.org/10.1016/j.ejpn.2012.09.004>
15. Ghezzi A, Moiola L, Pozzilli C, Brescia-Morra V, Gallo P, Grimaldi LM, Filippi M, G GC, Neurology MSSG-ISo (2015) Natalizumab in the pediatric MS population: results of the Italian registry. *BMC Neurol* 15:174. <https://doi.org/10.1186/s12883-015-0433-y>
16. Ghezzi A, Pozzilli C, Grimaldi LM, Moiola L, Brescia-Morra V, Lugaresi A, Lus G, Rinaldi F, Rocca MA, Trojano M, Bianchi A, Comi G, Filippi M, Italian MSSG (2013) Natalizumab in pediatric multiple sclerosis: results of a cohort of 55 cases. *Mult Scler* 19(8):1106–1112. <https://doi.org/10.1177/1352458512471878>
17. Kornek B, Aboul-Enein F, Rostasy K, Milos RI, Steiner I, Penzien J, Hellwig K, Pitarokoili K, Storm van's Gravesande K, Karenfort M, Blaschek A, Meyer A, Seidl R, Debelic D, Vass K, Prayer D, Kristoferitsch W, Bayas A (2013) Natalizumab therapy for highly active pediatric multiple sclerosis. *JAMA Neurol* 70(4):469–475. <https://doi.org/10.1001/jamaneurol.2013.923>
18. Cohen BA, Khan O, Jeffery DR, Bashir K, Rizvi SA, Fox EJ, Agius M, Bashir R, Collins TE, Herndon R, Kinkel P, Mikol DD, Picone MA, Rivera V, Tornatore C, Zwibel H (2004) Identifying and treating patients with suboptimal responses. *Neurology* 63(12 Suppl 6):S33–S40. https://doi.org/10.1212/wnl.63.12_suppl_6.s33

Publisher's note Springer Nature remains neutral with regard to jurisdictional claims in published maps and institutional affiliations.